

FIG 1

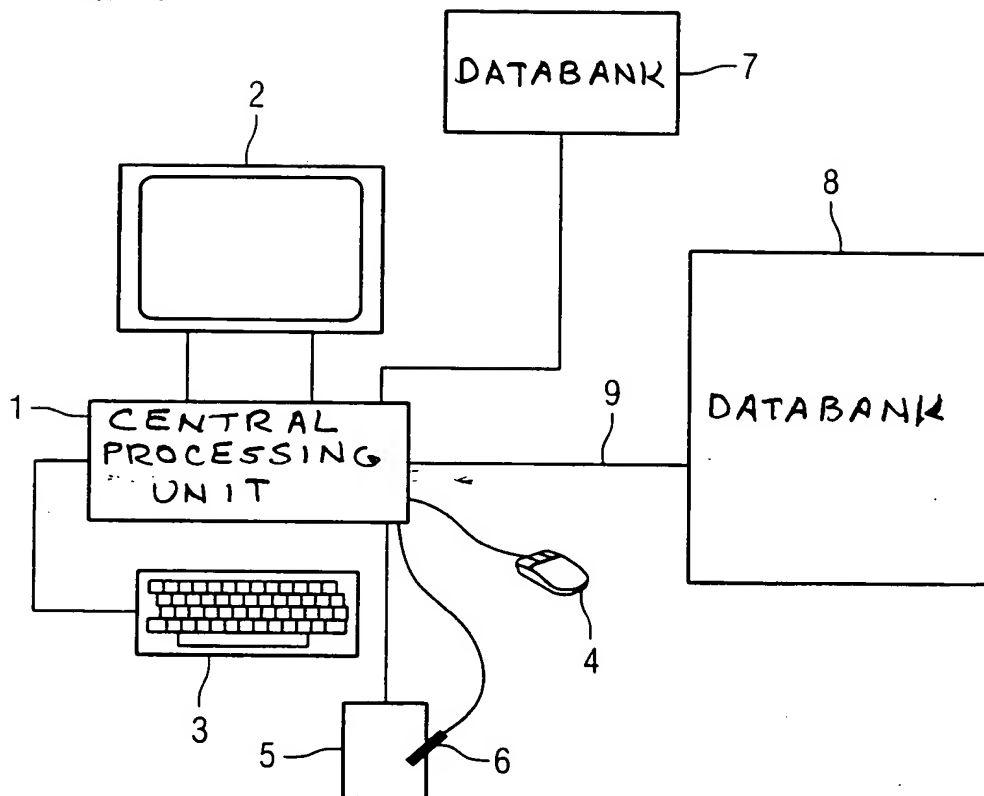

FIG 2



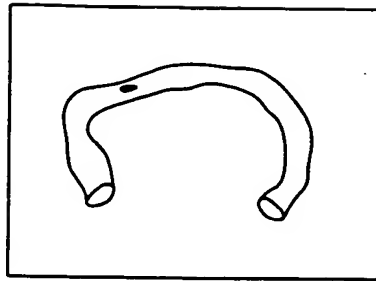

MR lower intestine colon  
various expert levels:

- experts
- specialist doctor
- assistant doctor
- beginner

Considered by the doctor



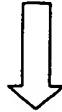

FIG 3



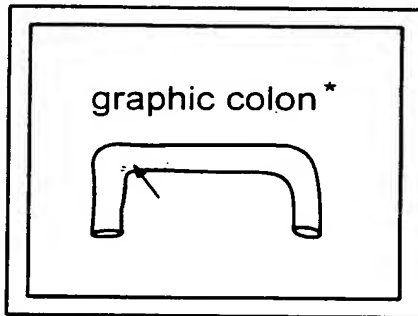

graphic colon \*

\*stored with all anatomical and pathophysiological information

FIG 4

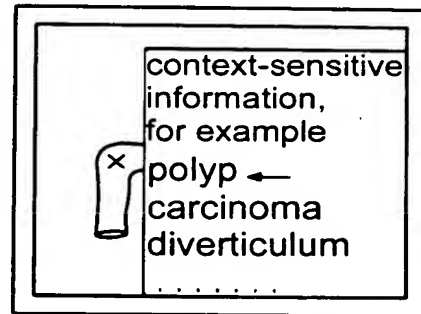

FIG 5

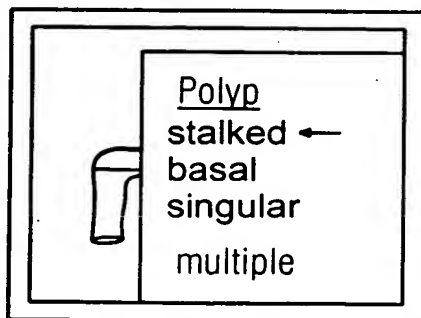

FIG 6



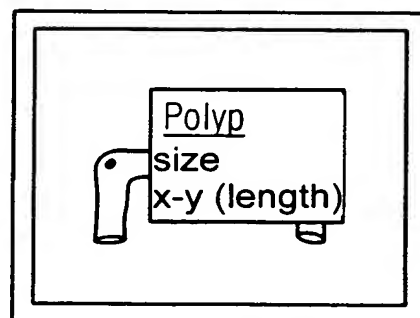

and  
end  
of the  
finding

FIG 7



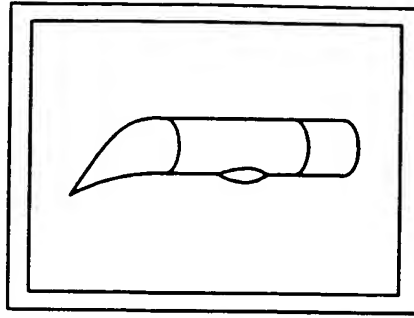

for example, liver diagnostic  
Gastro

FIG 8



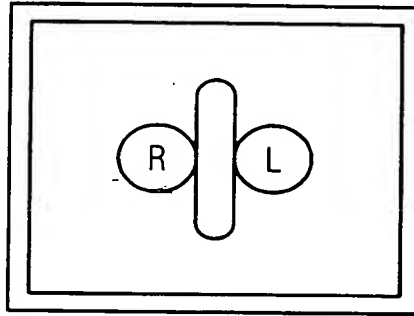

for example, thyroid diagnostic  
NUK

FIG 9



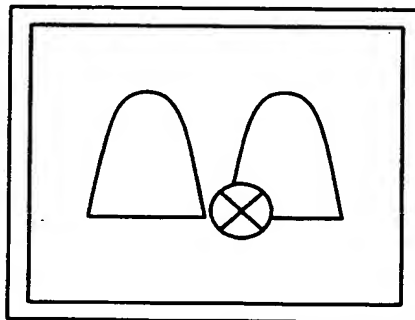

for example, lung diagnostic  
Cardiac

FIG 10

